

**Name...,
Xyo SF M, SJ
Date**



I- Complain - History

- ◆ *Problem: Date*
-LH lameness
- ◆ *Anamnesis:*
-End 2004:

-Then...
- ◆ *Physical activity:*
-Rest

II- Clinical examination

◆ *Physical examination:*

➡ *Distension*

- *Left gluteal muscle atrophy*

-



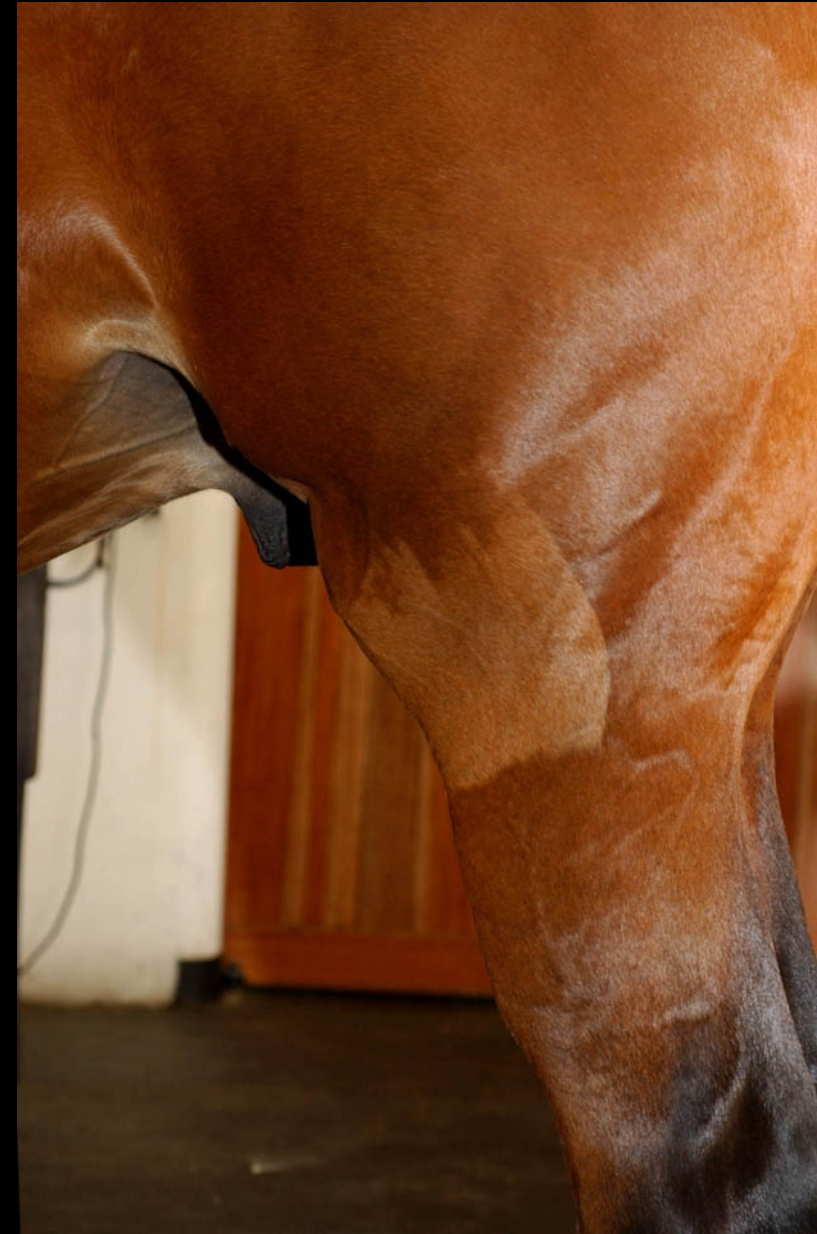

◆ *Dynamic examination:* ➡ **VIDEO**



◆ *Dynamic examination: SYNTHESIS*

□ *Walk*

- *Reduced ...*

□ *Trot*

- *LH lameness (grade 2/5) at the trot
in straight line, on hard ground*
- *Worsening on the corresponding circle (3/5):
left circle - limb inside*
- *Positive LH FT (L° 3/5)*

□ *Canter*

- *Reduced ...*

III- Diagnostic approach:

- *Diagnostic analgesia* ?
- *Radiography* ?
- *Ultrasonography* ?
- *Other* ?

☞ *Imaging of XXX based on physical examination and ...!*

◆ *Radiographic examination: Date*

👉 *conclusion*

- *soft tissue ...*

- *bone ...*

◆ *Ultrasonographic examination*



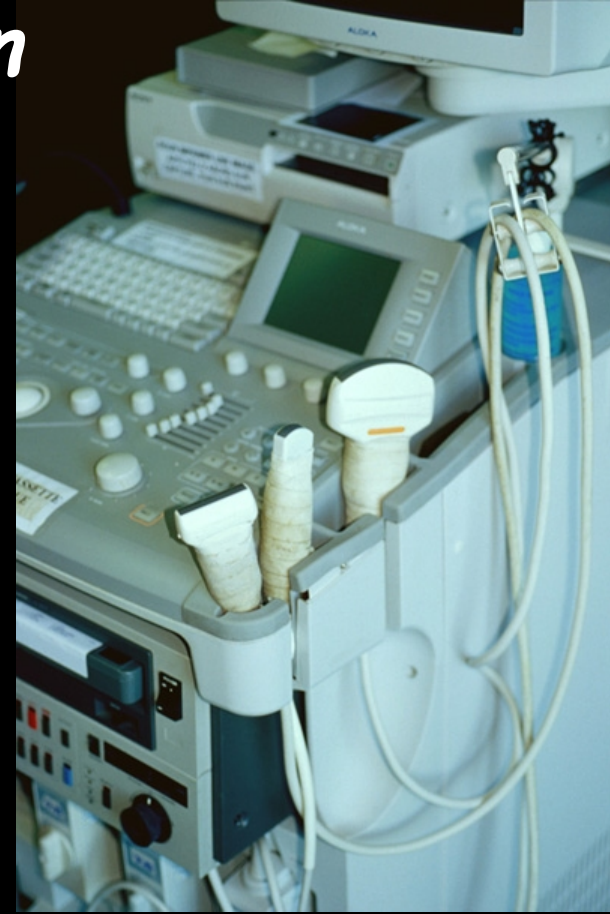

👉 *conclusion*

- *soft tissue ...*

- *bone ...*

IV- Conclusions / Management

◆ *Diagnosis*

1- Lesion of the

2-

◆ *Management*

□ *Corrective shoeing:*

1- Shoe with reduction of

□ *Physical activity:*

1- Rest during ... with ...

◆ Treatment

□ Local treatment

1- USG injection of ...

2- ???

□ Systemic treatment

1- X

2- Y

□ Surgical treatment

1- X

2- Y

□ Any other ideas ...

- ...

◆ *Prognosis*

1- Fair for ...

-Reason:

2- Reasonably good for ...

◆ *Follow up - Outcome*

- *Re-examined on ...*

- *lame again in...*

V- Discussion

A- Diagnosis/documentation

1- Key-aspects ...

2- Interest of ...

V- Discussion

B- Epidemiology

1- Rare lesion

2- Other cases

V- Discussion

C- Etiopathogenesis

- *WB X rotation*

- *Flexion ??*

- ...

V- Discussion

D- Prognosis

- *Key criteria:*

1-

2- *Management...*

V- Discussion

E- Any other data ...